

## Bibliografía

- Wallace DJ. The use of quinacrine (Atabrine) in rheumatic diseases: A reexamination. *Semin Arthritis Rheum*. 1989;18:282–96.
- Buyon JP, Cohen P, Merrill JT, Gilkeson G, Kaplan M, James J, et al. A highlight from the LUPUS 2014 meeting: Eight great ideas. *Lupus Sci Med*. 2015;2:e000087.
- Wallace DJ, Linker-Israeli M, Metzger AL, Stecher VJ. The relevance of antimalarial therapy with regard to thrombosis, hypercholesterolemia and cytokines in SLE. *Lupus*. 1993;2 Suppl 1:S13–5.
- Petri M. Hydroxychloroquine use in the Baltimore lupus cohort: Effects on lipids, glucose and thrombosis. *Lupus*. 1996;5 Suppl 1:S16–22.
- Toubi E, Rosner I, Rozenbaum M, Kessel A, Golan TD. The benefit of combining hydroxychloroquine with quinacrine in the treatment of SLE patients. *Lupus*. 2000;9:92–5.
- Cavazzana I, Sala R, Bazzani C, Ceribelli A, Zane C, Cattaneo R, et al. Treatment of lupus skin involvement with quinacrine and hydroxychloroquine. *Lupus*. 2009;18:735–9.
- González-Sixto B, García-Doval I, Oliveira R, Posada C, García-Cruz MA, Cruces M. Quinacrine in the treatment of cutaneous lupus erythematosus: Practical aspects and a case series [Article in Spanish]. *Actas Dermosifiliogr*. 2010;101:54–8.
- Benoit S, Goebeler M. Mepacrine in recalcitrant cutaneous lupus erythematosus: Old-fashioned or still useful? *Acta Derm Venerol*. 2015;95:596–9.
- Pérez-López I, Martínez-López A, Tercedor-Sánchez J, Ruiz-Villaverde R. Where should we position antimalarial drug combinations in the management of refractory cutaneous lupus erythematosus? *Actas Dermosifiliogr*. 2016;107:521–2.
- Ang GC, Werth VP. Combination antimalarials in the treatment of cutaneous dermatomyositis: A retrospective study. *Arch Dermatol*. 2005;141:855–9.

P. García-Montero\*, J. del Boz, J.F. Millán-Cayetano y M. de Troya-Martín

*Departamento de Dermatología, Hospital Costa del Sol, Marbella, Málaga, España*

\* Autor para correspondencia.

Correo electrónico: [garciamonteropablo@gmail.com](mailto:garciamonteropablo@gmail.com) (P. García-Montero).

<http://dx.doi.org/10.1016/j.ad.2016.07.002>

## Concomitant Pyoderma Gangrenosum and Erythema Nodosum in a Patient With Ulcerative Colitis



### Pioderma gangrenoso concomitante y eritema nudoso en paciente con colitis ulcerosa

Dear Editor,

A 40-year-old woman was admitted to our hospital with a painful ulcer on her leg and fever of over 38°C. She had been diagnosed with ulcerative colitis (UC) 14 years earlier and was on treatment with mesalazine, 3600 mg/d, and prednisolone at doses of up to 40 mg/d. Infliximab, 5 mg/kg, plus azathioprine, 50 mg/d, had been added to her treatment a year prior to admission and had been administered 8 times in total. The patient also reported atopic dermatitis since childhood. One week prior to admission she experienced painful erythema of sudden onset on the lower leg; the lesion became ulcerated 4 days later. She denied any history of trauma or bruising.

Physical examination revealed a very tender ulcer measuring 3 cm × 1.5 cm on the left lower leg (Fig. 1A). The ulcer had irregular, elevated borders with edema. Laboratory tests revealed a white blood cell count of 7100 cells/μL, with 67% neutrophils, and elevation of C-reactive protein levels (9.15 mg/dL) and of the erythrocyte sedimentation rate (39 mm/h). Serum levels of interleukin (IL) 8 were extremely high (1860 pg/mL). Bacterial culture was sterile. A biopsy taken from the border of the ulcer showed a diffuse neutrophil infiltrate in the dermis and subcutaneous adipose tissue (Fig. 1B and C). On the second day of hospitalization, the patient developed tender erythema on both

her lower legs and on her right thigh. Physical examination revealed a number of poorly defined, indurated, pale pink-erythematous papules measuring 1 cm × 1 cm on the right knee (Fig. 1D) and on both lower legs. On histology, a neutrophilic infiltrate was observed in the subcutaneous adipose tissue (most intense in the septa) (Fig. 1E). The ulcer had reepithelialized completely 2 months after starting treatment with systemic prednisolone, 25 mg/d. The prednisolone dose was then gradually tapered to complete withdrawal 5 months later, with no relapse of the pyoderma gangrenosum (PG). Both infliximab and azathioprine were continued throughout the course of steroid treatment.

PG and erythema nodosum (EN) are skin lesions associated with UC.<sup>1</sup> In general, such manifestations appear to be related to activity of the intestinal disease; however, some patients develop skin lesions despite remission of their bowel condition. Our patient developed a deep ulcer on her lower leg, followed by painful erythematous subcutaneous nodules at an interval of several days, despite control of her intestinal disease. To date, counting our patient, only 5 five cases of concomitant PG and EN have been reported.<sup>2,3</sup> The details of these patients, all women aged between 19 and 49 years, are summarized in Table 1. One patient had Crohn disease, the other 4 had UC. Skin symptoms appeared simultaneously with an exacerbation of the intestinal disease in all cases except in our patient. Arthritis was observed in 1 case. Systemic steroids were used in 4 cases, with an adequate response, and 1 case was successfully treated using tacrolimus and granulocytapheresis.<sup>3</sup> Very rarely, PG can be induced by tumor necrosis factor (TNF) inhibitors<sup>4</sup>; however, we ruled out the possibility of biologics-induced PG in our patient because the administration of infliximab to control her intestinal symptoms after the onset of her PG and EN did not exacerbate either the skin or the joint manifestations. Furthermore, azathioprine was continued throughout



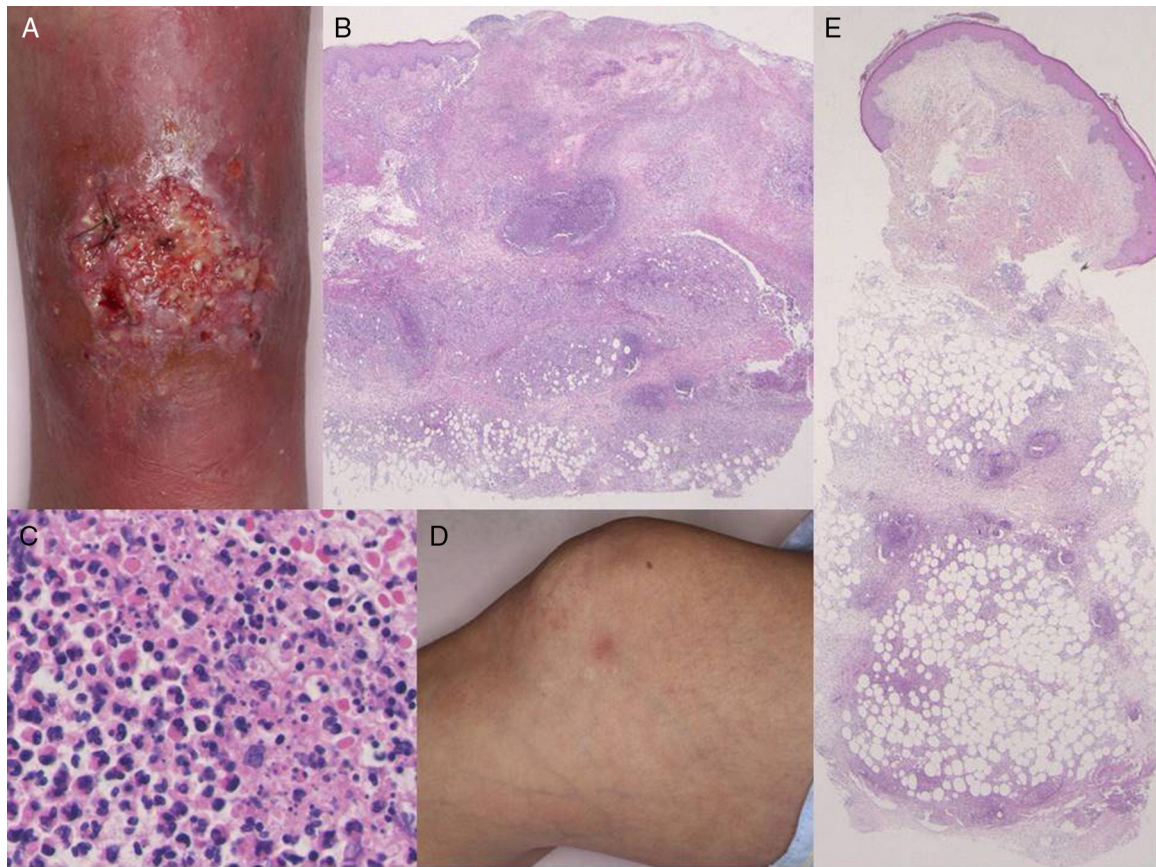

**Figure 1** (A) Deep ulcerative lesions on the lower leg. (B) Histological features showing a dense neutrophil infiltrate in the upper to mid-dermis. Hematoxylin and eosin (H&E), original magnification  $\times 40$ . (C) Higher magnification reveals prominent neutrophil infiltration and extravasation of red blood cells. H&E, original magnification  $\times 400$ . (D) Painful, subcutaneous erythematous nodules on the knee. (E) Histology shows cellular infiltrates most intense in the subcutaneous septa. H&E, original magnification  $\times 40$ .

the course of steroid treatment, indicating that PG and EN were not related to azathioprine.

Our patient complained of flu-like symptoms, such as rhinitis and fever, which may have triggered neutrophil acti-

vation and recruitment to the skin via chemokines such as IL-8, a potent neutrophil chemoattractant. Neutrophil priming can occur in response to a number of stimuli, including TNF- $\alpha$ , IL-8, and granulocyte macrophage-colony

**Table 1** Clinical features of patients with inflammatory bowel disease and concomitant pyoderma gangrenosum and erythema nodosum.

Case	Age/sex	IBD	Duration of IBD, y	Control of IBD	Arthritis	PG	EN	Time lag	Therapy	Reference
1	19/F	CD	3	Exacerbation	No	Scalp, face, trunk, extremities	Calf	Simultaneous	Hydrocortisone, azathioprine	2
2	20/F	UC	2	Exacerbation	No	Popliteal fossa	Lower leg	Simultaneous	Hydrocortisone, ciclosporin	2
3	49/F	UC	25	Exacerbation	Yes	Calf	Extremities	Simultaneous	Hydrocortisone	2
4	44/F	UC	3	Exacerbation	No	Back, thigh	Lower leg	3 days	Tacrolimus, granulocyteapheresis	3
5	40/F	UC	14	Stable	No	Lower leg	Lower leg, thigh	7 days	Prednisolone	Present case

**Abbreviations:** CD, Crohn disease; EN, erythema nodosum; F, female; IBD, inflammatory bowel disease; M, male; PG, pyoderma gangrenosum; UC, ulcerative colitis.

stimulating factor. In the present case, serum IL-8 was very significantly elevated; this interleukin is also able to induce the production of reactive oxygen species, leading to skin damage.<sup>5</sup>

A further factor to be taken into account in our patient was that she had had atopic dermatitis since childhood. Previous studies have shown an association between atopic dermatitis and UC,<sup>6</sup> and an increased risk of inflammatory bowel disease among patients with atopic dermatitis.<sup>7</sup> However, other studies have not observed a statistically significant increase in the prevalence of atopic dermatitis among patients with UC compared with healthy controls.<sup>8</sup> Possible mechanisms may include an impaired barrier function, potential sharing of type 2 T-helper cell cytokines, and thymic stromal lymphopoietin (TSLP).<sup>9</sup>

In summary, we have described the rare case of a patient with UC who developed concurrent PG and EN not related to the activity of her intestinal disease. Reporting of similar cases will help to clarify the mechanisms of the aseptic neutrophilic disorders, such as the so-called aseptic abscess syndrome.

### Conflict of interests

The authors declare no conflict of interests.

### Bibliografía

- Huang BL, Chandra S, Shih DQ. Skin manifestations of inflammatory bowel disease. *Front Physiol.* 2012;3:1–13.
- Goldberg I, Finkel O, Gat A, Sprecher E, de Morentin HM. Concomitant occurrence of pyoderma gangrenosum and erythema nodosum in inflammatory bowel disease. *Isr Med Assoc J.* 2014;16:168–70.
- Urushihata M, Ishii K, Kanto H, Ochi Y, Morita H, Ishiko A. A case of ulcerative colitis accompanied by pyoderma gangrenosum and erythema nodosum successfully treated with tacrolimus and granulocytapheresis. *Pract Dermatol.* 2014;36:43–6 [in Japanese].
- Kikuchi N, Hiraiwa T, Ohashi T, Hanami Y, Satoh M, Takenoshita H, et al. Pyoderma gangrenosum possibly triggered by adalimumab. *Eur J Dermatol.* 2012;22:804–5.
- Swain SD, Rohn TT, Quinn MT. Neutrophil priming in host defense: role of oxidants as priming agents. *Antioxid Redox Signal.* 2002;4:69–83.
- Niwa Y, Sumi H, Akamatsu H. An association between ulcerative colitis and atopic dermatitis, diseases of impaired superficial barriers. *J Investig Dermatol.* 2004;123:999–1000.
- Schmitt J, Schwarz K, Baurecht H, Hotze M, Fölster-Holst R, Rodriguez E, et al. Atopic dermatitis is associated with an increased risk for rheumatoid arthritis and inflammatory bowel disease, and a decreased risk for type 1 diabetes. *J Allergy Clin Immunol.* 2015 [Epub ahead of print].
- Boneberger A, Weiss EH, Calvo M, Radon K. Atopic manifestations in patients with ulcerative colitis: a report from Chile. *J Investig Allergol Clin Immunol.* 2012;22:73–5.
- Fornasa G, Tsilingiri K, Caprioli F, Botti F, Mapelli M, Meller S, et al. Dichotomy of short and long thymic stromal lymphopoietin isoforms in inflammatory disorders of the bowel and skin. *J Allergy Clin Immunol.* 2015;136:413–22.

N. Kikuchi\*, N. Matsumura, T. Hiraiwa, Y. Kato, M. Satoh, T. Yamamoto

*Department of Dermatology, Fukushima Medical University, Fukushima, Japan*

\* Corresponding author.

*E-mail address:* nobuyuk@fmu.ac.jp (N. Kikuchi).

<http://dx.doi.org/10.1016/j.ad.2016.06.007>

## Non-AIDS Kaposi sarcoma in the external ear



### Sarcoma de Kaposi del oído externo, no asociado con SIDA

*Dear Editor*

Kaposi sarcoma (KS) is an uncommon, malignant, multifocal systemic disease derived from the proliferation of endothelial cells. The disease has predominant cutaneous involvement and follows a benign course, but in severe cases it can affect other organs, especially the gastrointestinal tract and the lungs. In 1994, Chang et al.<sup>1</sup> demonstrated that human herpesvirus type 8 (HHV-8) infection is involved in the etiology of KS. Its presence has been detected in over 90% of biological tissues affected, and it is now considered a valuable diagnostic marker of the disease. Classic KS (described in 1872 by Moritz Kaposi) is the most common form of KS, and it usually affects elderly males of Eastern European or Mediterranean origin. Clinically, it manifests as red-bluish papules, plaques, and nodules on the lower extremities that exhibit a slow but steady growth. There are 4 types of

KS: classic KS, endemic (African) KS, immunocompromised (iatrogenic) KS (related to aggressive immunosuppressive treatment), and AIDS-related (epidemic) KS. A new variant related to homosexuality was recently described in men who have sex with men: non-human immunodeficiency virus (HIV)-associated KS.<sup>2</sup>

We describe a rare presentation of KS of the external ear in an immunocompetent patient. A 77-year-old woman came to our dermatology department with a firm, slow-growing, red-bluish nodule measuring 1.4 cm in diameter on the anterior helix of the right pinna (Fig. 1). She was otherwise well and had no relevant past history of skin disorders, other medical conditions, or associated immunosuppression. The tumor was painless, and there was no bleeding or lymphadenopathy. It had a vascular appearance, and the tentative diagnosis was pyogenic granuloma, although other diagnoses considered were amelanotic melanoma, epidermoid carcinoma, Merkel cell carcinoma, and atypical fibroxanthoma. The lesion was excised completely, and histologic examination revealed a proliferation of fine, irregular vascular channels, with erythrocyte extravasation and minimal pleomorphism and mitotic activity (Fig. 2). Positive staining of spindle cells with CD31, CD34, and HHV-